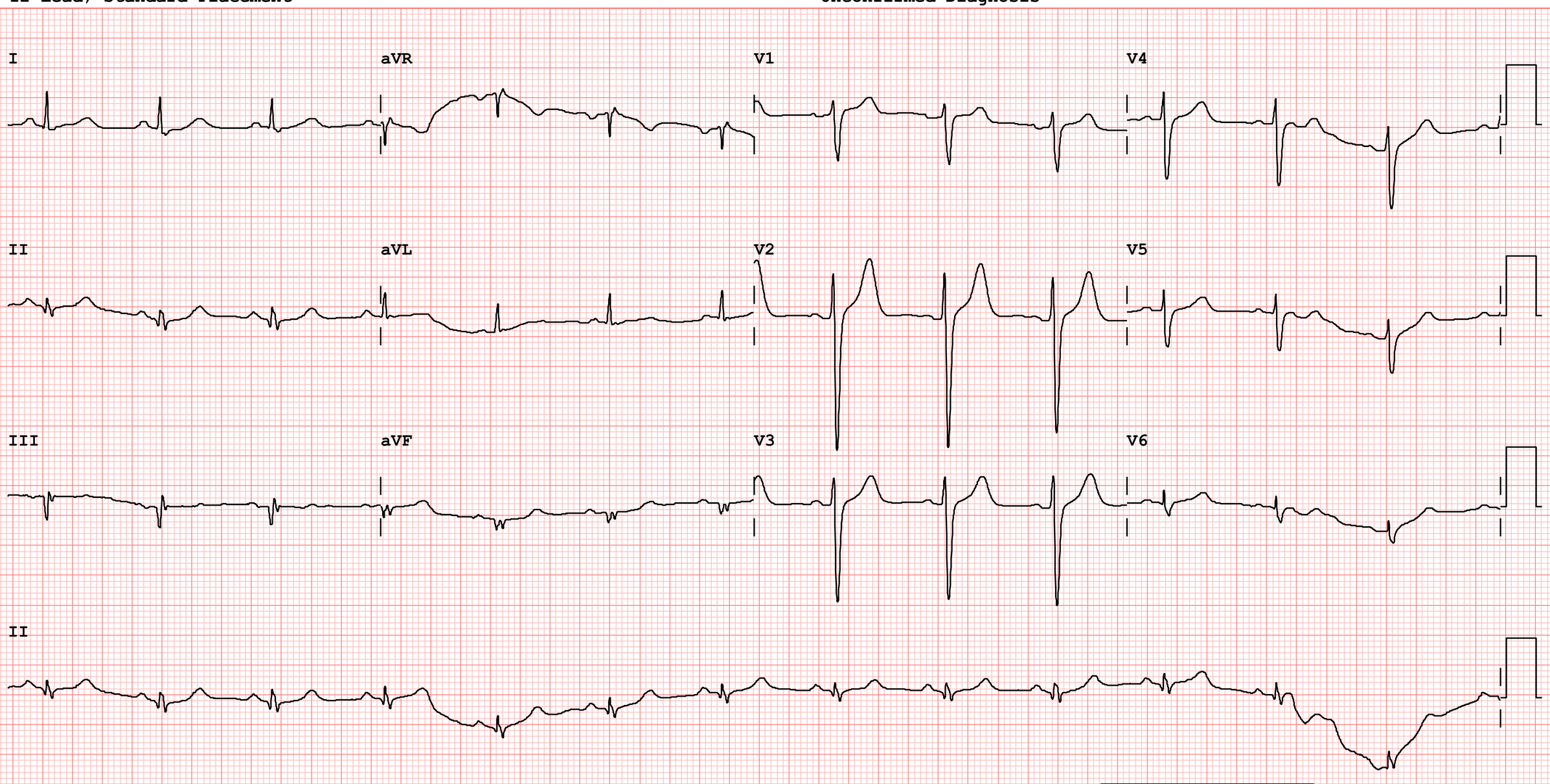
MD MERAJUDDIN 27/10/2020 10:45:37

45 Years Male SRINIVASA HEART CENTRE,HNK,WGL.

Rate	80	. SINUS RHYTHM	normal P axis, V-rate 50- 99
RR	750	. ABNORMAL R-WAVE PROGRESSION, LATE TRANSITION	QRS area<0 in V5/V6
PR	131	. INFERIOR INFARCT, OLD	Q >35mS, II III aVF
QRSD	102		
QT	389		
QTcB	449		
QTcF	428		
--AXIS--			
P	31		
QRS	-45		
T	35		

- ABNORMAL ECG -

12 Lead; Standard Placement Unconfirmed Diagnosis



Device: Speed: 25 mm/sec Limb: 10 mm/mV Chest: 10.0 mm/mV F 60~ 0.15-150 Hz 100B CL P?